

Managing Anaesthesia Complexities in Ascending Aorta Surgeries in patients with Marfan Syndrome

Dr. More Sandeep, Dr. Dixit Prerana, Dr. Umbarkar Sanjeeta

Seth G S Medical College & K. E. M. Hospital, Parel, Mumbai

Publication Date: 2025/01/29

Abstract: Connective tissue disorders like Marfan's Syndrome, Loeyz-Dietz syndrome and Ehlers-Danlos syndrome are associated with variable degrees of annulo-aortic ectasia and cystic medial necrosis of the aortic wall. These patients present to cardiac surgical units with a spectrum of disorders ranging from aortic insufficiency, aortic root dilatation, ascending aortic aneurysm and dissection and pose unique anaesthetic challenges for the cardiac anaesthesiologist. These cases need a systematic, multidisciplinary, case-based understanding for the perioperative management in view of increasing prevalence of aortic root disorders.

We came across 25 cases for ascending aorta repair surgeries over one year at our tertiary cardiac care centre, out of which we present here a case series of four patients who had associated Marfan Syndrome as diagnosed using the Ghent criteria. Through this series, we want to emphasize on a thorough understanding of various aspects of anaesthesia management including preoperative optimization, positioning, intraoperative monitoring and care as well as post-operative complications expected in this patient subset.

Keywords: Marfan's Syndrome, Connective Tissue Disorders, Aortic Root Disorders, Ascending Aorta Aneurysm, Aortic Dissection, Bentall Procedure.

How to Cite: Dr. More Sandeep, Dr. Dixit Prerana, Dr. Umbarkar Sanjeeta (2025). Managing Anaesthesia Complexities in Ascending Aorta Surgeries in patients with Marfan Syndrome. *International Journal of Innovative Science and Research Technology*, 10(1), 1176-1180. <https://doi.org/10.5281/zenodo.14759712>

I. INTRODUCTION

Connective tissue disorders (CTDs) form a heterogeneous group of relatively rare disorders primarily involving the structural proteins of the body tissues¹. Marfan's syndrome with a reported incidence of 1 in 3000 to 5000 individuals occurs due to defect in the FBN1 gene of chromosome 15 responsible for formation and functioning of the structural protein, fibrillin². A spectrum of multiorgan involvement results along with cystic medial degeneration of the aortic wall with decreased collagen fibrils, reduced aortic structural integrity and annulo-aortic ectasia³. Ocular association like ectopia lentis is a common finding and is a part of diagnostic Ghent criteria⁴. Associated musculoskeletal abnormalities include arachnodactyly, thoracolumbar scoliosis and pectus deformities.. Overcrowding of ribs and associated pulmonary interstitial involvement along with the features mentioned above make these patients a unique anaesthetic challenge for perioperative management⁴.

At our tertiary cardiac care centre, we came across 25 cases for ascending aorta repair surgery in the past 1 year, out of which seven patients had associated connective tissue disorders.

We present here a case series of four patients who had Marfan Syndrome as diagnosed using the Ghent criteria^{4,5} and presented with ascending aorta involvement of varying degrees. Increasing prevalence has recently been noted for aortic disorders⁶. Through this case series we want to throw light on the various anaesthetic challenges including preoperative optimization, positioning, intraoperative monitoring and post-operative complications expected in this patient subset.

II. ANAESTHESIA MANAGEMENT IN MARFAN'S SYNDROME FOR AORTIC ROOT DISORDERS INVOLVED FOLLOWING COMMON STEPS IN OUR CENTRE

All patients underwent a detailed pre-operative anaesthesia evaluation. After written informed consent, the patients were wheeled in the operation theatre. The cases planned for discussion in this series did not have involvement of the aortic arch vessels hence left radial artery and right internal jugular vein were cannulated for all patients under local anaesthesia. This was followed by induction of general anaesthesia and endotracheal intubation followed by cannulation of the left femoral artery.

The right femoral artery was spared in all cases if needed for establishing peripheral cardiopulmonary bypass at any step. Anaesthesia was maintained with oxygen, air and sevoflurane along with sedation mixture of Inj. Fentanyl, Inj. Midazolam and Inj. Vecuronium. Monitoring included pulse-oximetry, electrocardiogram, invasive blood pressure monitoring, entropy and Near infrared spectroscopy (NIRS) for cerebral oximetry. Additionally, somatic NIRS sensors were attached for monitoring renal and spinal cord oxygen saturation.

III. CASE BASED APPROACH OF THE CASES WAS AS FOLLOWS.

➤ Case 1 -

40-year-old female patient presented with sudden onset sharp stabbing back pain and progressive dyspnoea on exertion since 1 month. She was diagnosed with Stanford type A aortic dissection with dissection flap originating from the root of aorta and extending up-to the descending thoracic aorta however sparing the arch vessels. There was associated severe aortic regurgitation and prolapse of the anterior mitral leaflet causing moderate mitral regurgitation. The patient had a blood pressure of 180/60 mm Hg on presentation which was managed using Inj. Nitroglycerine infusion and beta blockers in the critical care unit, pre-operatively. The patient had severe double S shaped thoracolumbar kyphoscoliosis since birth because of which she was unable to lie down supine and always needed 45 to 60 degrees semi recumbent positioning. She had mild obstructive pulmonary function tests and received bronchodilators for pre-operative optimization after consultation with pulmonary medicine. In the operation theatre, the patient was given a ramp using 2 pillows under the neck and 1 pillow under the thoracic curve. Central line insertion in the internal jugular vein was challenging as Trendelenburg position could not be given because of the fixed spine deformity and the same was done using ultrasound guidance under local anaesthesia. Anticipating difficulty in intubation due to the positioning, we used bougie guided video-laryngoscopy for intubation. Trans-oesophageal echocardiography probe insertion was attempted once but could not be negotiated beyond the nasopharynx due to inability to move the neck of the patient. Surgical positioning was done using adequate pressure padding at scapulae, axilla, occiput and lumbar curvature.

After sternotomy, complete heparinisation was achieved and antegrade perfusion was established using left common carotid artery with an 8mm Dacron graft. Aortic cross clamp was applied just distal to the innominate artery. The patient underwent Bentall procedure with St. Jude aortic valved conduit no. 21 and coronary buttons were implanted on the conduit. The intraoperative course was uneventful and the patient was shifted to intensive care unit with Inj. Nitroglycerine infusion 1 mg/ml @1 ml/hour. She was extubated on post operative day 2 being hemodynamically stable and conscious and oriented. However, she developed type 2 respiratory failure and was put on non-invasive ventilation on day 3. Gradual desaturation developed and the patient had to be reintubated after which she succumbed to ARDS and respiratory collapse on post operative day 5.

➤ Case 2 -

37-year-old female presented with progressive dyspnoea on exertion since past 5-6 months and was diagnosed with aortic root dilatation and severe aortic regurgitation, severe tricuspid regurgitation and severe pulmonary hypertension on echocardiography. She was known case of Marfan's syndrome with mild kyphoscoliosis and hypermobile joints since the past 20 years and had mild obstruction on pulmonary function tests. Pre-operative pulmonary optimization with bronchodilators was done. Hemodynamic optimisation was done using beta blockers and ACE inhibitors. Anaesthesia management included ramp positioning and adequate padding of pressure points. Intubation was done in deep plane of anaesthesia with gentle video – laryngoscopy with cervical spine stability. Modified Bentall procedure was performed using St. Jude's Aortic valved conduit no. 27 and coronary buttons were preserved by sparing a rim of aorta around the annulus. During the procedure, the native aortic valve was noted to be floppy with 6 x 6.5 cm dilatation of ascending aorta and transition zone at the ascending aorta and arch junction. Intraoperative haemodynamics remained stable and patient could be weaned off cardiopulmonary bypass with minimal inotropic supports using Inj. Adrenaline 0.05 mcg/kg/min and Inj. Nitroglycerine 1mg/ml @2ml/hour. Postoperative course was uneventful and gradual weaning from ventilatory support was done over 24 hours. After 3 days of ICU stay and follow-up in ward, patient was discharged home on postoperative day 9.



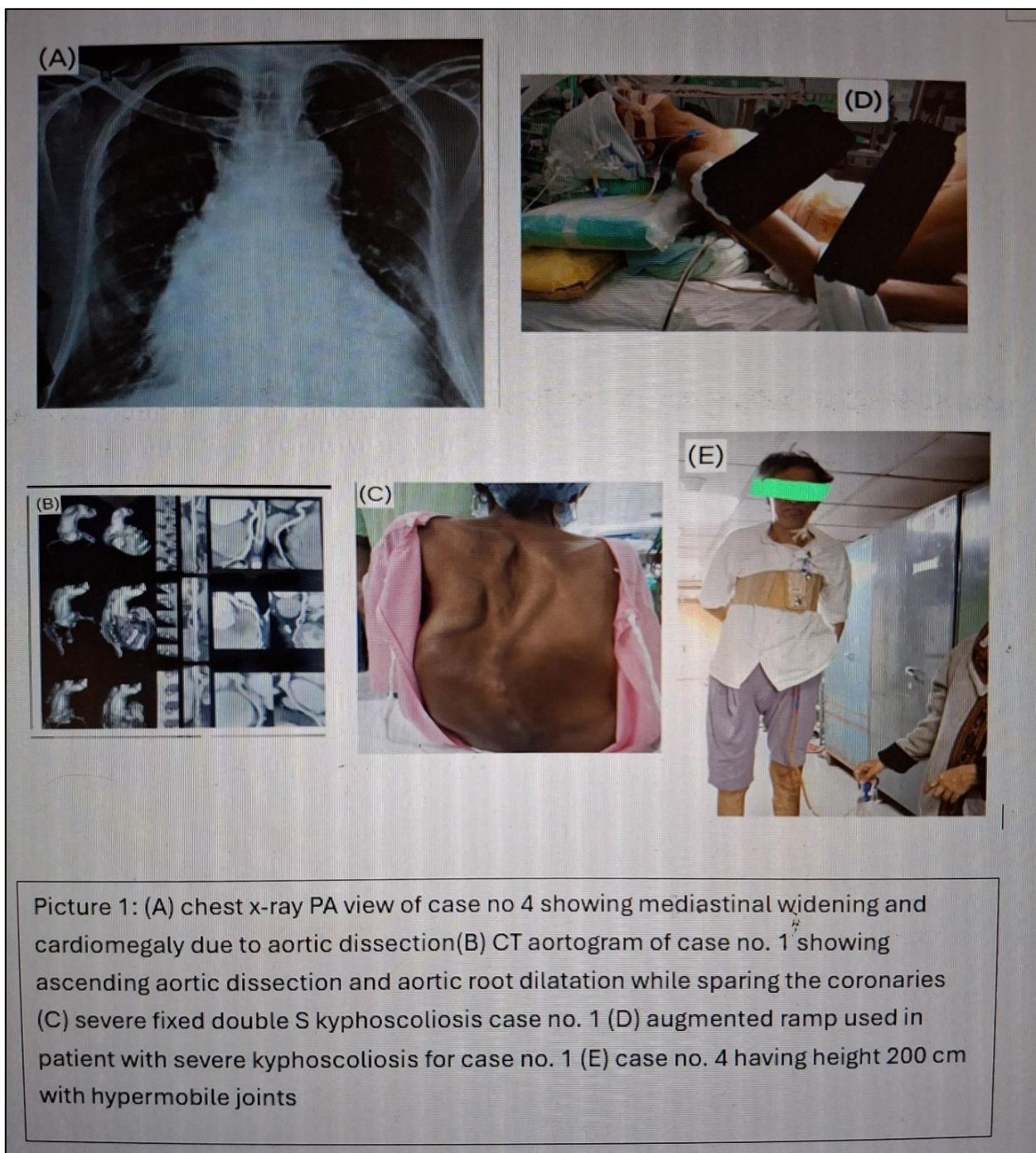

➤ Case 3 -

44-year-old male patient, known case of Marfan's syndrome and bicuspid aortic valve since last 17 years, presented with worsening dyspnoea on exertion from NYHA grade II to IV in the past 8 to 9 months. Transthoracic echocardiography revealed ascending aortic aneurysm with severe aortic regurgitation and severe mitral regurgitation and ejection fraction 30%. Patient was monitored in preoperative critical care unit after securing left radial artery cannulation for invasive blood pressure measurement and started on Inj. Dobutamine 5 mcg/kg/min via right internal jugular vein. Urgent surgical repair was planned. Intraoperative transoesophageal echocardiography revealed aortic annulus diameter 31 mm, ascending aorta diameter 51

mm and inter-sinus distance of 53 mm. Severe mitral regurgitation due to prolapse of A2P2 segment of mitral valve along with severe tricuspid insufficiency was also noted. Cardiopulmonary bypass was established with aortic cannulation immediately proximal to the innominate artery. Bentall procedure was done using graft conduit made with TTK Chitra mechanical valve no. 25 and Dacron straight graft no. 24. Coronary buttons were implanted on the graft and Alfieri stitch taken at the A2P2 segment for mitral valve repair. After weaning from cardiopulmonary bypass, there was significant blood loss due to oozing around the graft. The same was managed with transfusion of fresh frozen plasma and platelets concentrates supplemented with use of Inj. Fibrinogen concentrate 2 gm administered intravenously

after test dose. Patient was shifted to ICU with Inj. Adrenaline 0.05 mcg/kg/min, Inj. Noradrenaline 0.05 mcg/kg/min and Inj. Dobutamine 5 mcg/kg/min. Elective ventilation was done for 24 hours and after noticing stable drain output the patient was extubated. Postoperative blood transfusion was done to maintain haemoglobin levels more than 9 g%. Inotropic supports were gradually weaned during the 6 days stay in ICU and patient was discharged home on day 12.

➤ Case 4 -

58-year male patient presented with intermittent anginal chest pain radiating to back for 1 year with increasing intensity in the past 1 month. He had associated dyspnoea on exertion NYHA grade II. Echocardiography revealed aneurysmal dilatation of ascending aorta with Stanford type Aortic dissection with severe aortic insufficiency. CT aortogram revealed dissection flap originating 1.7 cm distal to the sinus of Valsalva and extending till the left subclavian artery but sparing the arch vessels and coronary arteries. The patient had a height of 200 cm with hypermobile joints and arm span (205 cm) more than height. Standard operating room table was extended to give proper positioning to the patient with adequate padding of pressure points. General anaesthesia was induced and intubation done with video-laryngoscopy and bougie guidance in view of anticipated difficult intubation. Elective peripheral cardiopulmonary bypass was established using femoral artery and right atrial cannulation, guided by intraoperative transoesophageal echocardiography. Bentall procedure was performed using St. Jude mechanical valved conduit number 25. True and false lumen of aorta were sandwiched surgically and adequacy of the same confirmed using TEE. Coronary button insertion was done on the graft conduit and patient was weaned off cardiopulmonary bypass with Inj. Adrenaline 0.05 mcg/kg/min. Blood products were transfused to maintain haematocrit > 27. Patient was electively ventilated for 24 hours and had an uneventful ICU stay. He was discharged home on Postoperative day 10.

IV. DISCUSSION

Thoracic aortic aneurysm due to cystic medial degeneration can occur as a result of connective tissue disorders, inflammatory disorders like Takayasu's arteritis, rheumatic valve disease with post-stenotic aortic dilatation, intramural hematomas or diffuse arteriosclerotic disease⁶. Aneurysms in connective tissue disorders like Marfan Syndrome are unique due to deficiency of structural myofibrils in the aortic wall causing annulo-aortic ectasia. While elective surgical repair of the asymptomatic ascending aortic aneurysm is indicated at a diameter more than 50 mm in general population, the upper limit for a similar repair in patients with Marfan syndrome is reduced to more than 45 mm⁷. When left untreated, aortic dissection can be a catastrophic and life-threatening event requiring emergency high risk surgery with increased morbidity and mortality. Pericardial tamponade, congestive heart failure, stroke, myocardial infarction due to coronary ostial dissection and mal-perfusion of the visceral organs are the

most common causes of death after aortic dissection⁶. Perioperative anaesthesia goals in patients with aortic aneurysms aims at preventing hypertension in order to minimize risk of aneurysm rupture or extension of an already started dissection.

Ascending aortic surgeries have evolved over the past few decades beginning with Bentall technique which involves aortic valve and ascending aorta replacement along with direct reimplantation of the coronary arteries. This was later modified by formation of coronary ostial "buttons" that are attached to the graft in the Modified Bentall procedure^{9,10}. Other techniques also involve David procedure, Wheat procedure and others¹¹. Endovascular hybrid repair involving debranching and Thoracic Endovascular Aortic Repair (TEVAR) are the future of ascending aorta repair with much lesser perioperative morbidity¹².

The role of cardiac anaesthesiologist during all the above mentioned procedures in the operating room and catheterization laboratory is indispensable and has been further reinforced with the need to guide the procedures using transoesophageal echocardiography¹¹. Anaesthetic challenges are further exaggerated in special population groups like patients with connective tissue disorders with presence of skeletal malformations like long limbs, hypermobile joints, pectus deformities and kyphoscoliosis^{4,8}. Due to pectus deformities and as dilated aorta lies just beneath it, sternotomy may be crucial and there is a high chance of inadvertent injury to aorta causing hemodynamic collapse. Emergency peripheral bypass needs to be instituted and the patients should be thoroughly examined in the preoperative period for adequacy of femoral cannulation sites. Patient positioning holds utmost importance due to the presence of hypermobile joints. Excessive extension at a hypermobile atlanto-axial joint, may cause cervical cord injury and neurological damage during laryngoscopy and intubation⁴. Presence of kypho-scoliotic deformities as discussed in the cases here, need special attention during long aortic repair surgeries to avoid musculoskeletal injuries under anaesthesia.

The systemic nature of connective tissue disorders is also associated with increased risk of bleeding complications due to increased vessel fragility, spontaneous rupture and prolonged bleeding times¹³. This is further complicated with increased duration of cardio-pulmonary bypass and aortic cross clamp time due to inherent nature of the surgical procedure and the use of deep hypothermic circulatory arrest when needed^{14,15}. Surgical haemostasis after repair becomes crucial for successful outcome of patients. One patient in this study had fulminant intraoperative bleeding around the graft conduit which could be successfully managed using Fibrinogen concentrate. More studies regarding the use of fibrinogen and other haemostasis strategies are warranted for aortic repair, especially in patients with CTDs.

V. CONCLUSION

Elective as well as emergency aortic repair surgeries are becoming a major proportion of routine cardiothoracic operating rooms. Increased awareness and improving health education is bound to bring patients with connective tissue disorders to the hospital at a time where aortic aneurysmal diseases can be salvaged with minimal risk. Detailed understanding and multidisciplinary approach involving cardiologist, cardiac surgeon, cardiac anaesthesiologist and radiologist comprising the “aortic team” can offer patients with connective tissue disorders, a safe hospital stay and an improved long term quality of life.

REFERENCES

- [1]. Gaubitz M. Epidemiology of connective tissue disorders. *Rheumatology*. 2006 Oct 1;45(suppl_3):iii3-4.
- [2]. Salik I, Rawla P. Marfan Syndrome. [Updated 2023 Jan 23]. In: StatPearls [Internet]. Treasure Island (FL): StatPearls Publishing; 2024 Jan-. Available from: <https://www.ncbi.nlm.nih.gov/books/NBK537339>
- [3]. Schlatmann TJ, Becker AE. Pathogenesis of dissecting aneurysm of aorta: comparative histopathologic study of significance of medial changes. *The American journal of cardiology*. 1977 Jan 1;39(1):21-6.
- [4]. Pooja Kamat, Govinda Innani. Anaesthesia Management in a case of Marfans syndrome for Adenotonsillectomy: A case report. *MedPulse International Journal of Anesthesiology*. May 2022; 22(2):55-57
- [5]. Marfan.org/dx/rules
- [6]. Kouchoukos Nicholas, Blackstone Eugene, Hanley Frank, Kirklin James. "chronic thoracic and thoracoabdominal aortic disease" *Cardiac Surgery*, Kirklin, Baratt/Boyes 4th Edition, Elsevier Saunders, 2013, pp 973-1024
- [7]. 2022 ACC/AHA Guidelines for the Diagnosis and Management of Aortic disease: A Report of the American Heart Association/American College of Cardiology Joint Committee on Clinical Practice Guidelines
- [8]. Yamaguchi, Yoshikazu, Walter Samora, Jan E. Klamar, Dmitry Tumin, & Joseph D. Tobias. "Anesthetic Management of an Adolescent With Marfan Syndrome During Anterior Spinal Fusion." *Journal of Medical Cases* [Online], 9.11 (2018): 366-370. Web. 20 Aug. 2024
- [9]. Maddalo S, Beller J, DeAnda A. A Bentall is not a Bentall is not a Bentall: the evolution of aortic root surgery. *Aorta*. 2014 Oct;2(05):169-78
- [10]. Cherry C, DeBord S, Hickey C. The modified Bentall procedure for aortic root replacement. *AORN journal*. 2006 Jul;84(1):51-70.
- [11]. Patel Prakash, Augoustides John, “Thoracic aorta” *Cardiac Anaesthesia for Cardiac and Noncardiac surgery*, Kaplan Joel, 7th Edition, Elsevier, 2017, pp 843 to 882
- [12]. Ghoreishi M, Chahal D, Shah A, Kang J, Hirsch J, Tran D, McCloskey D, Shkullaku M, Gupta A, Strauss ER, Dahi S. First-in-Human Endovascular Aortic Root Repair (Endo-Bentall) for Acute Type A Dissection. *Circulation: Cardiovascular Interventions*. 2023 Oct;16(10):e013348.
- [13]. Malfait F, De Paepe A. Bleeding in the heritable connective tissue disorders: mechanisms, diagnosis and treatment. *Blood Rev*. 2009 Sep;23(5):191-7. doi: 10.1016/j.blre.2009.06.001. Epub 2009 Jul 9. PMID: 19592142
- [14]. Roberts A, Duncan EC, Hargrave P, Kingery DR, Barnes J, Horstemeyer DL, Stahl RF. Complications of Cardiopulmonary Bypass From an Anaesthesia Perspective: A Clinical Review. *HCA Healthc J Med*. 2023 Feb 28;4(1):13-21. doi: 10.36518/2689-0216.1525. PMID: 37426558; PMCID: PMC10327958.
- [15]. Dorotta I, Kimball-Jones P, Applegate R 2nd. Deep hypothermia and circulatory arrest in adults. *Semin Cardiothorac Vasc Anesth*. 2007 Mar;11(1):66-76. doi: 10.1177/1089253206297482. PMID: 17484175.